

Journal of Orthopedics & Bone Disorders

Image Article

Volume 1 Issue 4

Received Date: May 03, 2017 **Published Date**: May 09, 2017

Neglected Humeral Fracture Revealing Bone Hydatic Cyst

El bardai M*, Essekkal M, Mamai O, Marzouki A and Boutayeb F

Department of Trauma and Orthopedic Surgery, Morocco

*Corresponding author: El bardai Mohamed, Department of Trauma and

Orthopedic Surgery A Hassan II Teaching Hospital, Faculty of Medicine and Pharmacy Sidi Mohammed Ben Abdellah University Fez, Morocco, Email: mohamedelbardai@gmail.com

Bone hydatidosisis rare, his diagnose is often late because of its insidious evolution.

CT scan and IRM provide a diagnostic and a preoperative extension assessment.

Treatment is based on the association: surgery, hypertonic serum and albendazole.

Here, we describe a unique case of one bone hydatic cyst for a patient who had been suffering from Neglected humeral fracture.

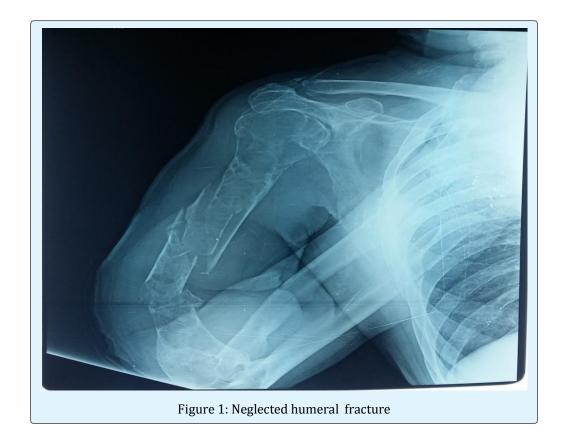

Journal of Orthopedics & Bone Disorders

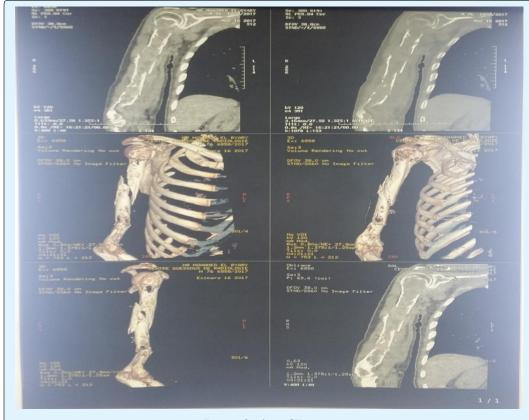

Figure 2: Arm CT scan.

