

Appendices



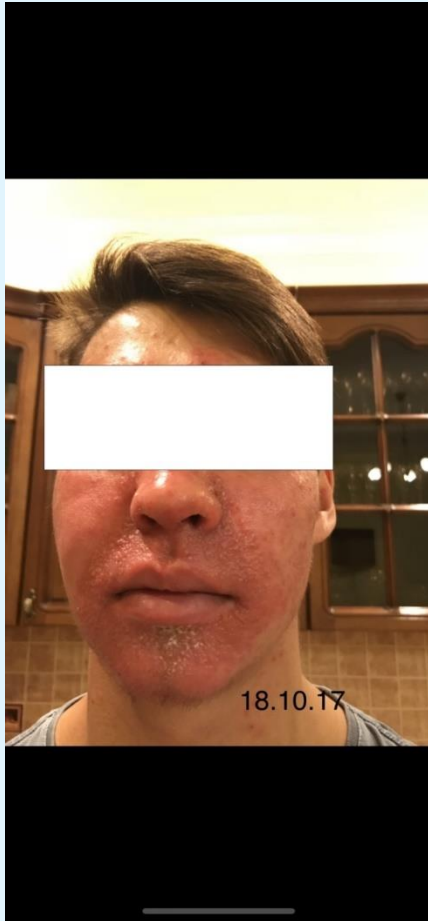

Figure 1: Relieving acute inflammatory symptoms.
October 2017 – December 2017

Diagnosis: Perioral dermatitis.
Prednisolone 30 mg, Furosemid 40 mg, Panangin®
(magnesium asparagine 140 mg, potassium
asparaginate 158 mg)



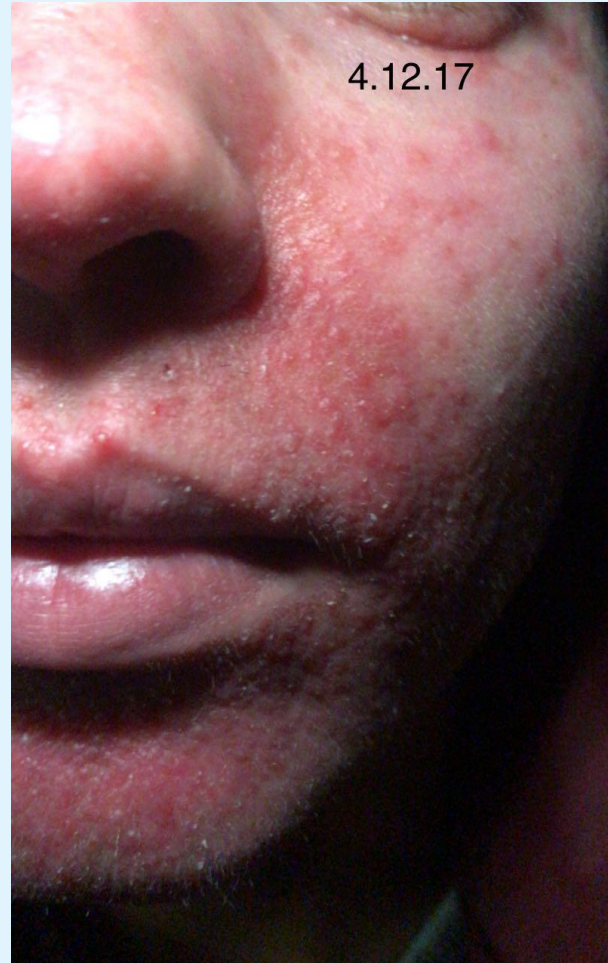

Figure 2: During treatment.
December 2017 – January 2018
Diagnosis: Acne vulgaris. Atopic dermatitis.
Vitamin D 15 000 IU / ml, Boric acid 2%



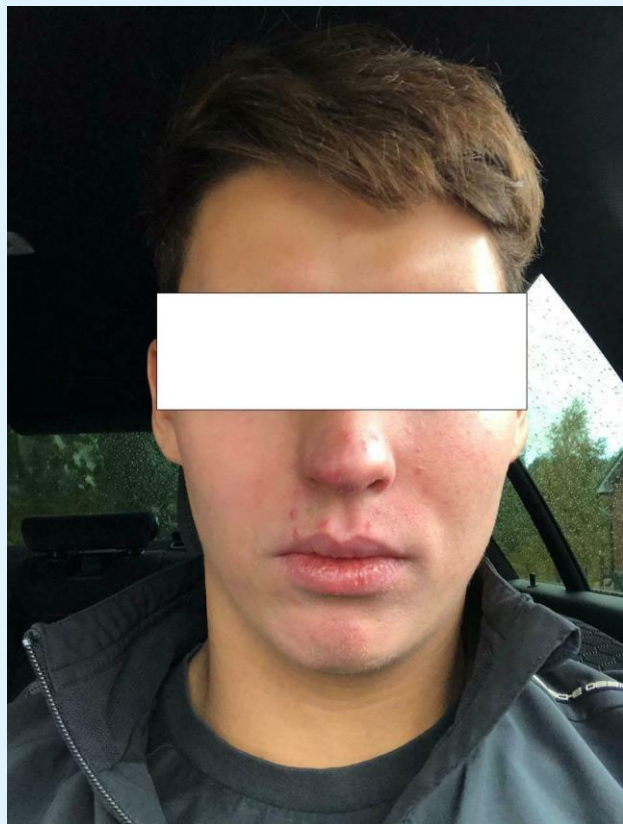

Figure 3: Convalescence.
February 2018- August 2018
Diagnosis: Atopic dermatitis. Acne vulgaris.
Isotretinoin 20 mg once daily.

